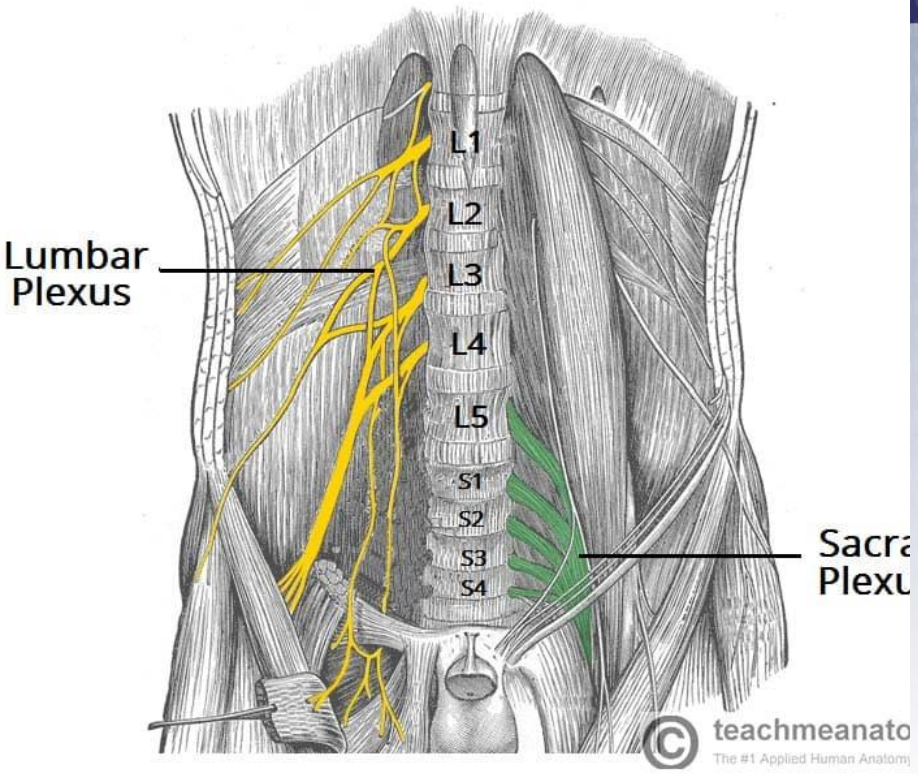
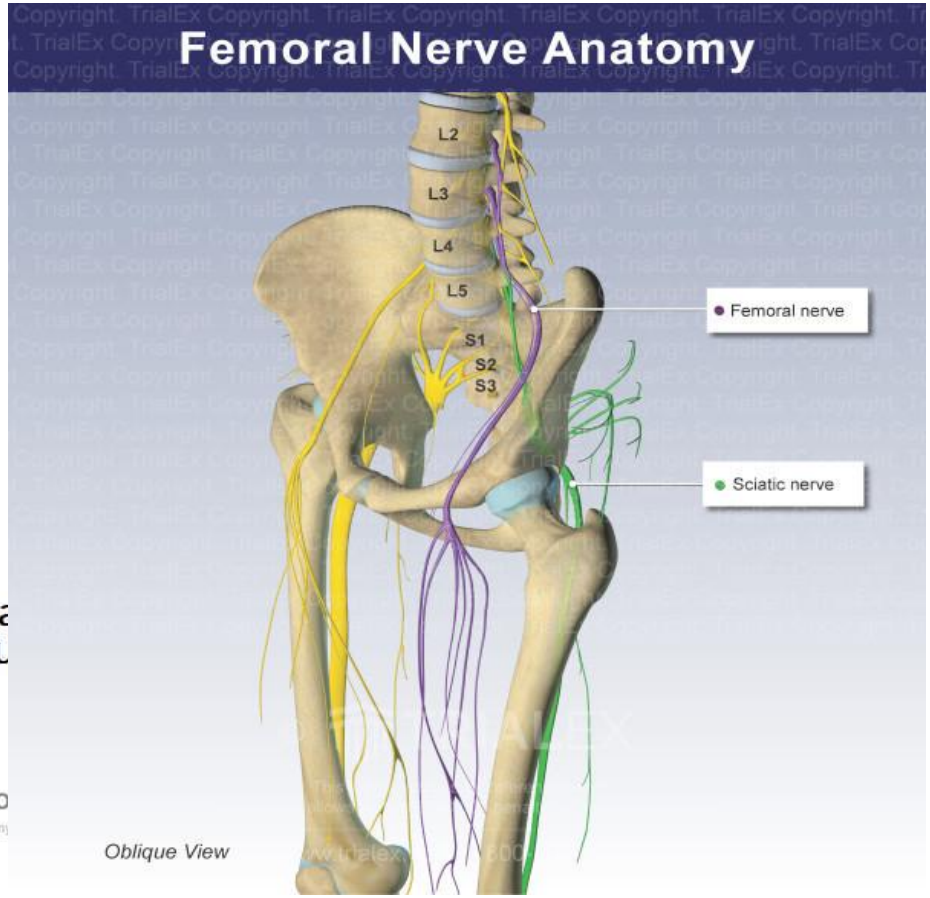
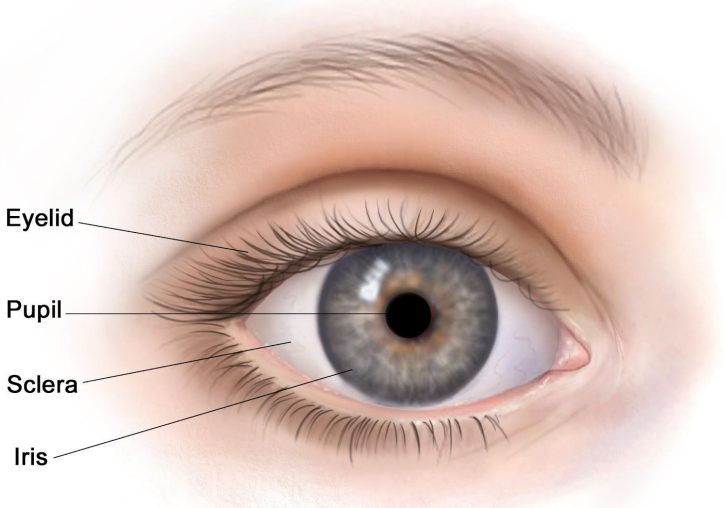
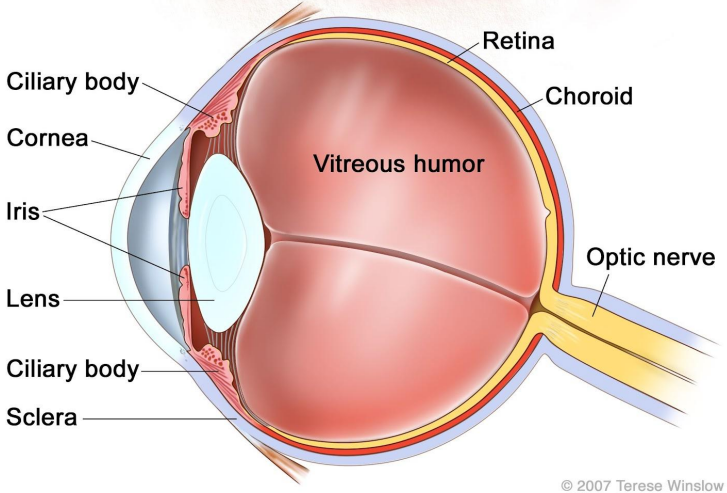
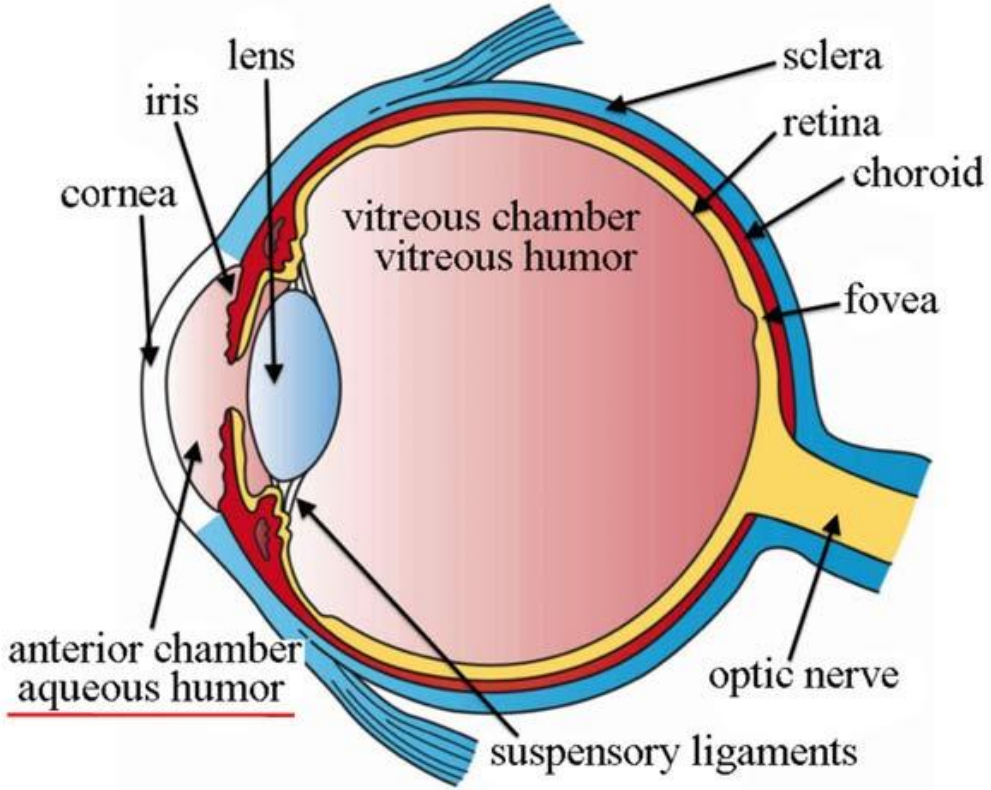

Lumbar Plexus
L1
L2
L3
L4
L5
S1
S2
S3
S4
Sacra Plexu
teachmeanato
The #1 Applied Human Anatom

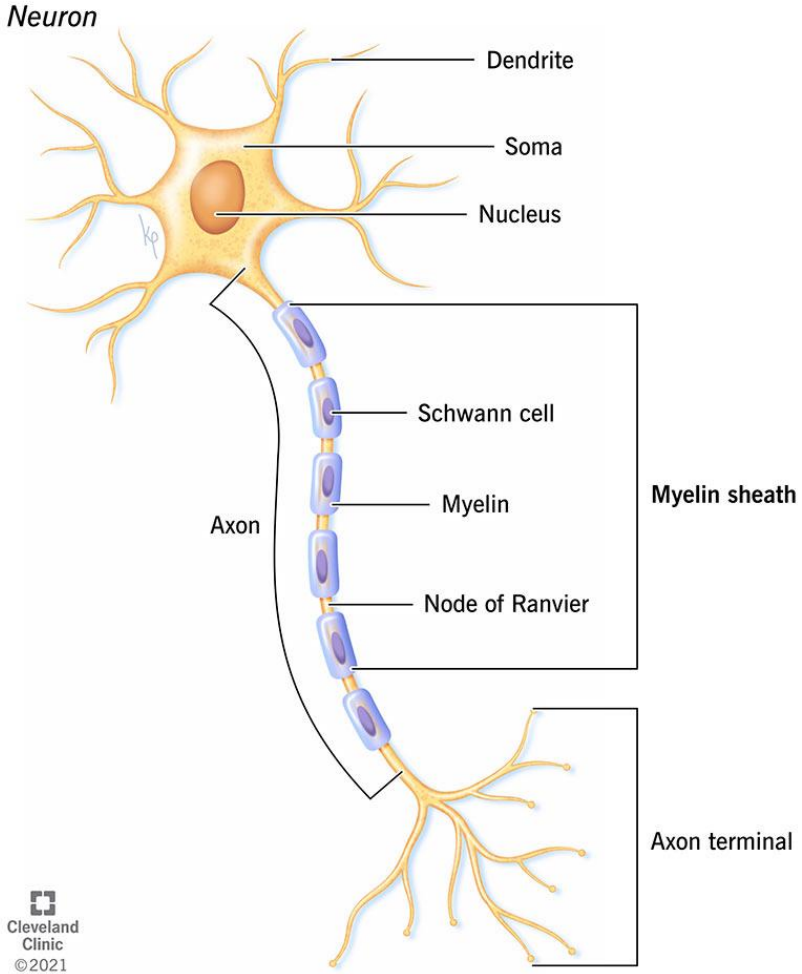

Femoral Nerve Anatomy
L2
L3
L4
L5
S1
S2
S3
Femoral nerve
Sciatic nerve
Oblique View

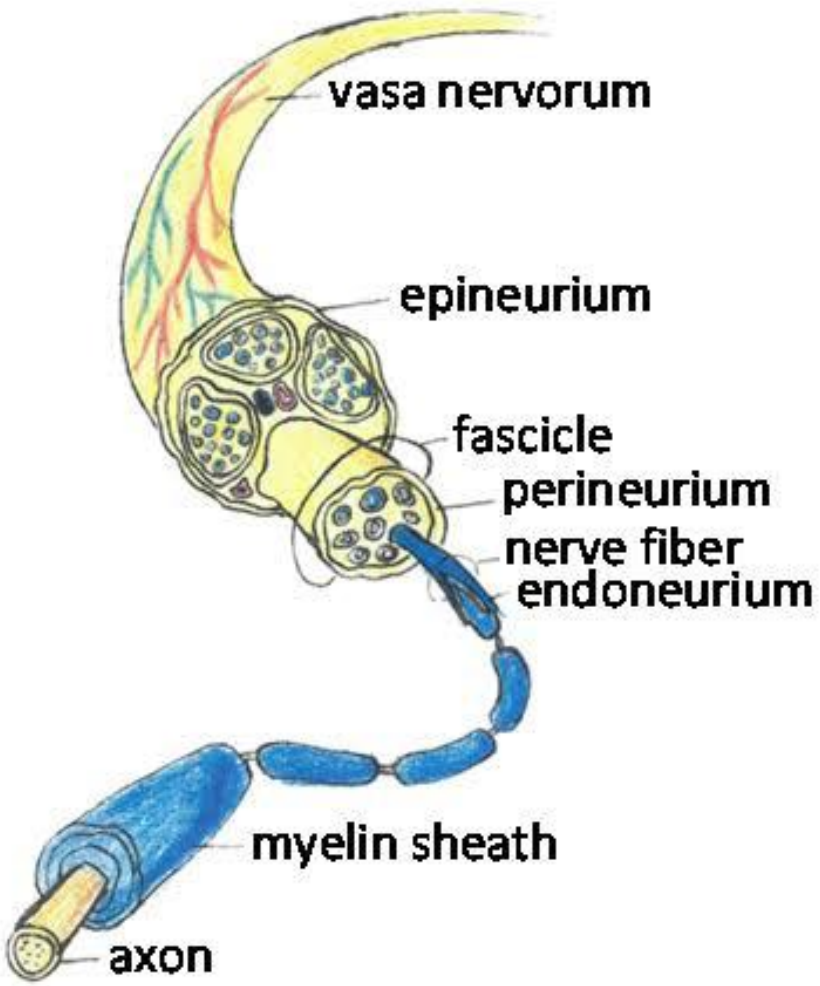


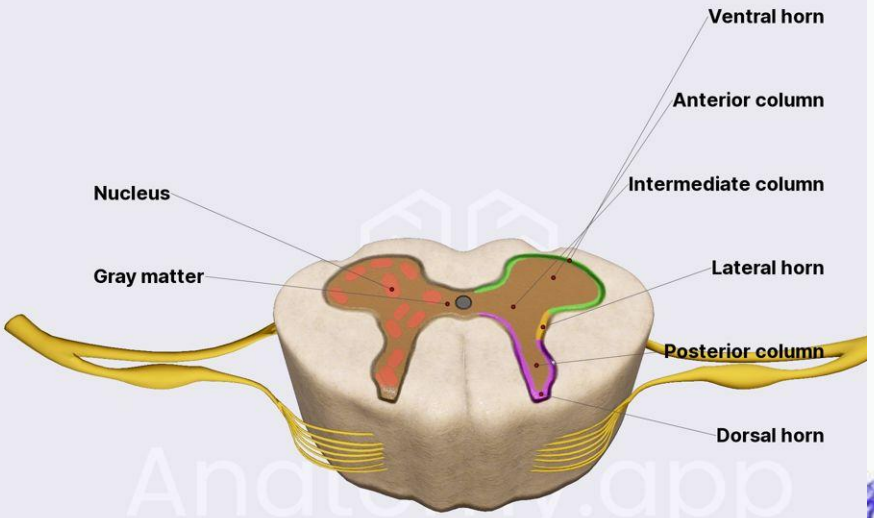


© 2007 Terese Winslow
U.S. Govt. has certain rights

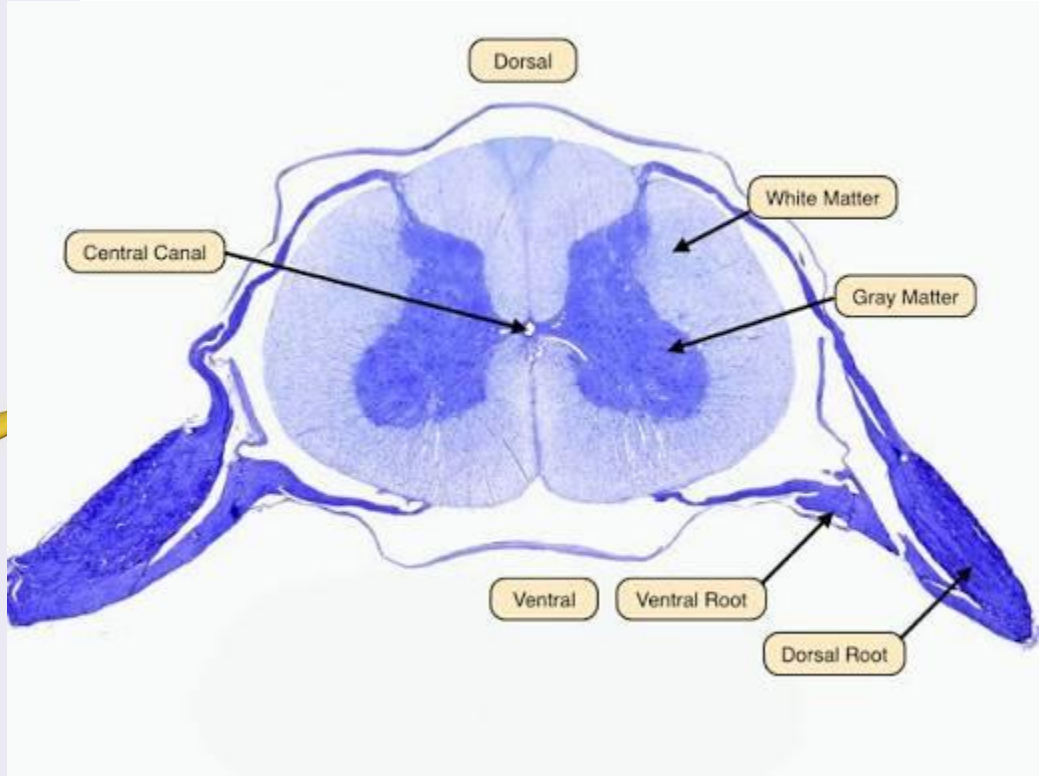


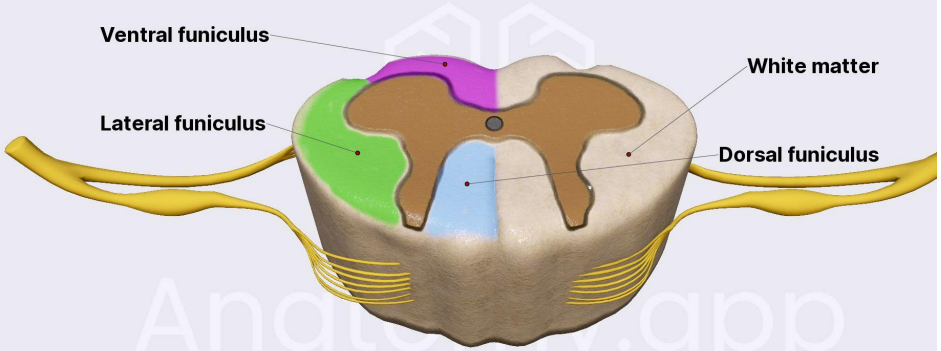

Neuron
Dendrite
Soma
Nucleus
Schwann cell
Myelin
Axon
Node of Ranvier
Myelin sheath
Axon terminal
Cleveland Clinic
©2021

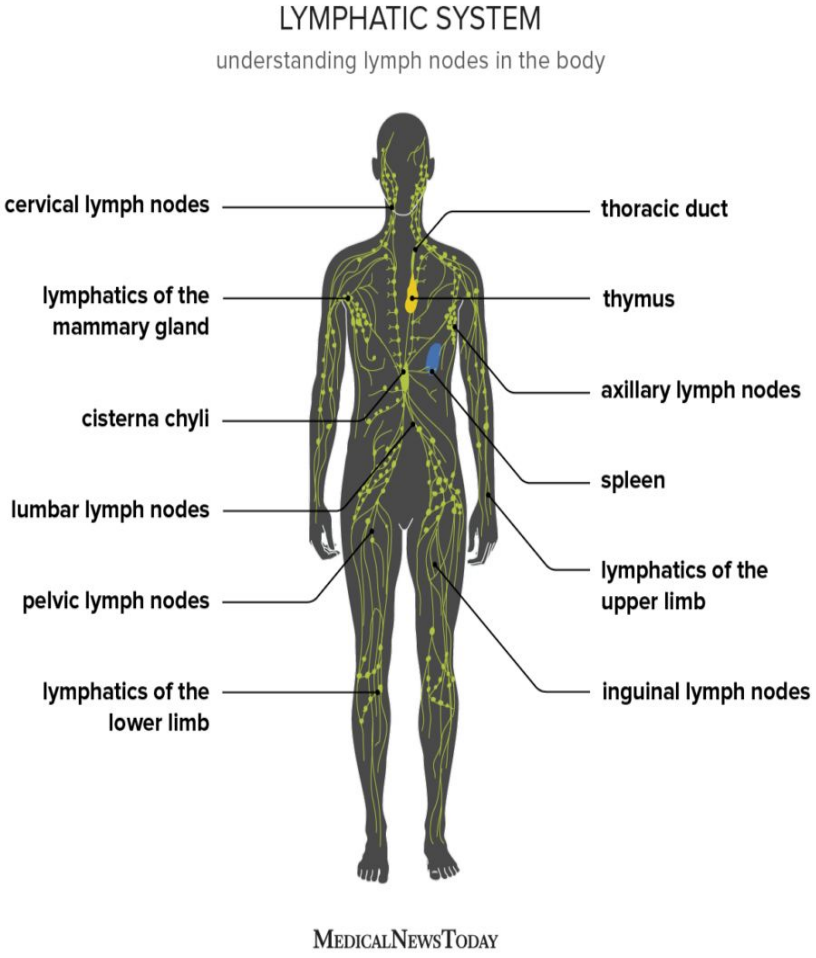

vasa nervorum
epineurium
fascicle
perineurium
nerve fiber
endoneurium
myelin sheath
axon


Ventral horn
Anterior column
Intermediate column
Nucleus
Gray matter
Lateral horn
Posterior column
Dorsal horn

Anatomy.app

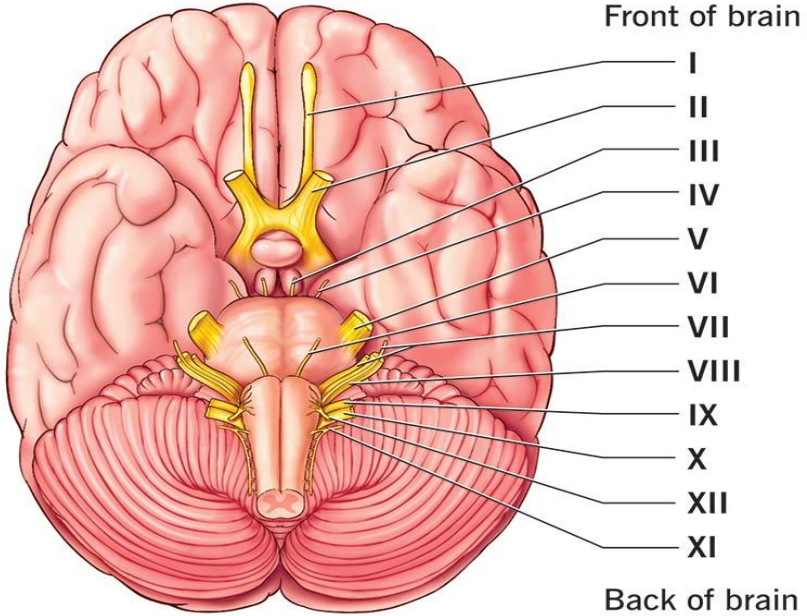

Dorsal
White Matter
Central Canal
Gray Matter
Ventral
Ventral Root
Dorsal Root


Ventral funiculus
White matter
Lateral funiculus
Dorsal funiculus


LYMPHATIC SYSTEM
understanding lymph nodes in the body
cervical lymph nodes
thoracic duct
lymphatics of the mammary gland
thymus
axillary lymph nodes
cisterna chyli
spleen
lumbar lymph nodes
lymphatics of the upper limb
pelvic lymph nodes
inguinal lymph nodes
lymphatics of the lower limb
MEDICALNEWSTODAY

Cranial nerves

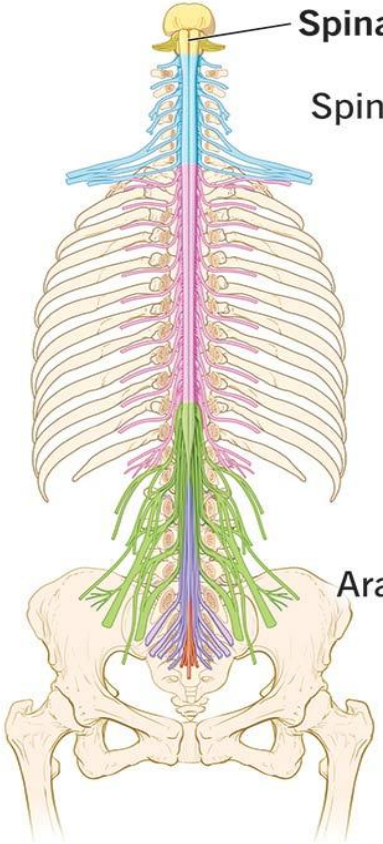
Bottom view of brain

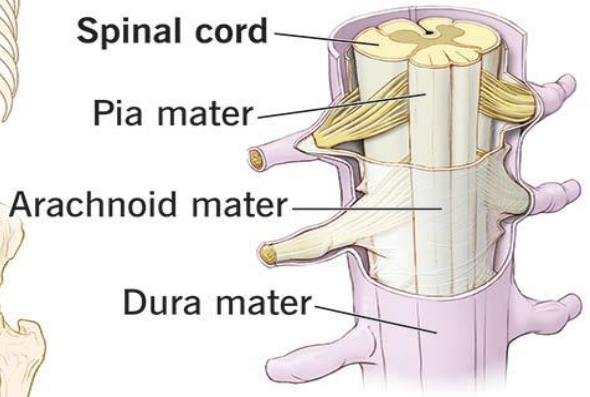


I	Olfactory nerve
II	Optic nerve
III	Oculomotor nerve
IV	Trochlear nerve
V	Trigeminal nerve
VI	Abducens nerve
VII	Facial nerve
VIII	Vestibulocochlear nerve
IX	Glossopharyngeal nerve
X	Vagus nerve
XI	Accessory nerve
XII	Hypoglossal nerve

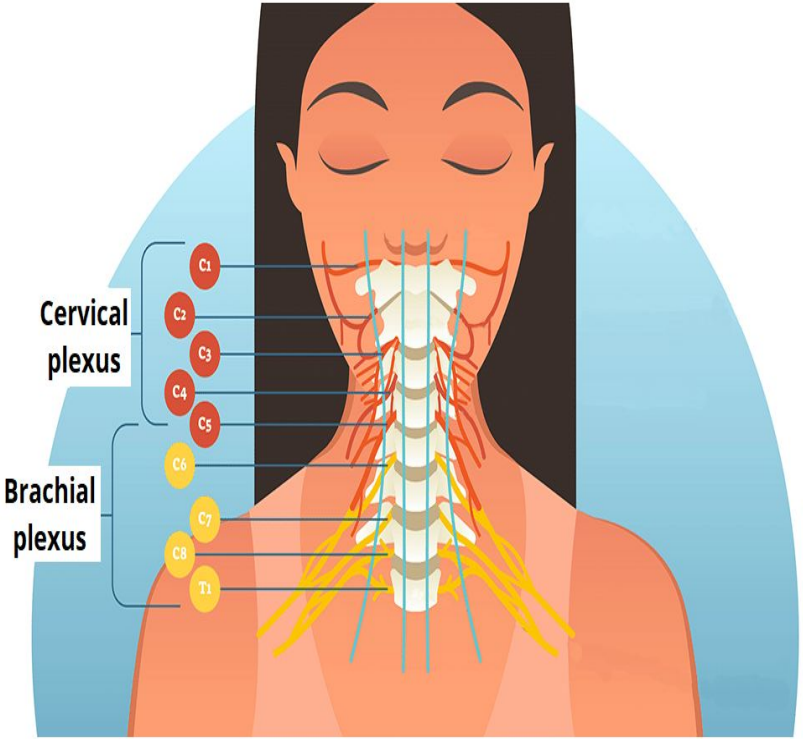
Cleveland Clinic ©2024

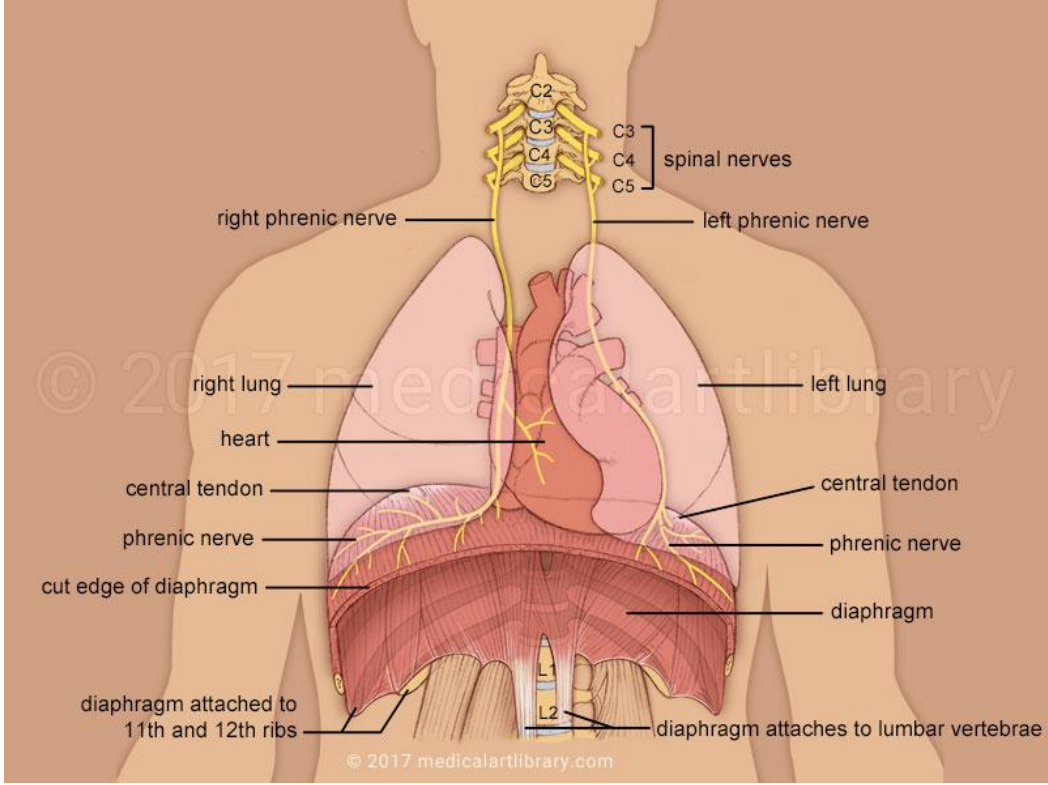
Spinal cord



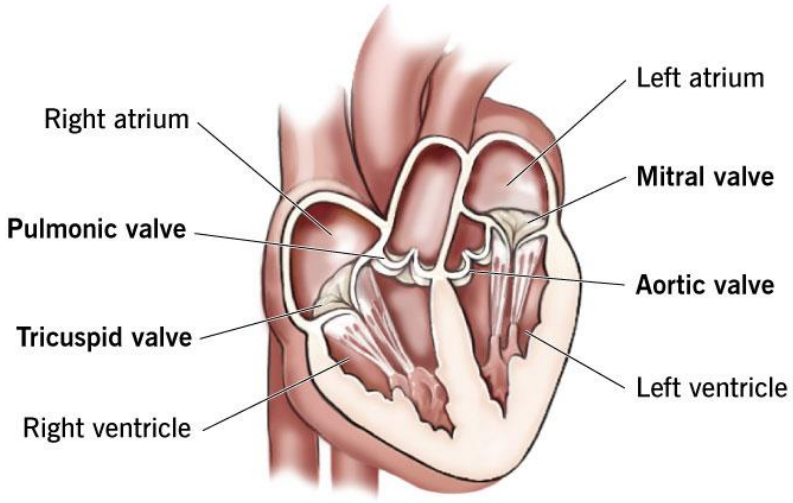


Cleveland Clinic ©2024


Cervical plexus
Brachial plexus
C1
C2
C3
C4
C5
C6
C7
C8
T1

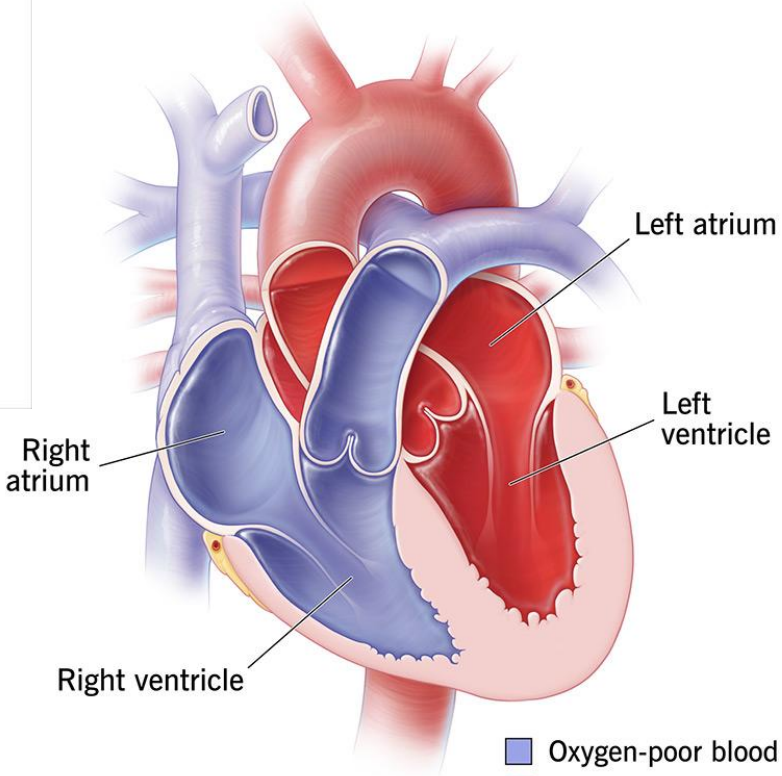

C2
C3
C4
C5
C3
C4
C5
spinal nerves
right phrenic nerve
left phrenic nerve
right lung
left lung
heart
central tendon
central tendon
phrenic nerve
phrenic nerve
cut edge of diaphragm
diaphragm
L1
L2
diaphragm attached to 11th and 12th ribs
diaphragm attaches to lumbar vertebrae
© 2017 medicalartlibrary.com

Heart Valves



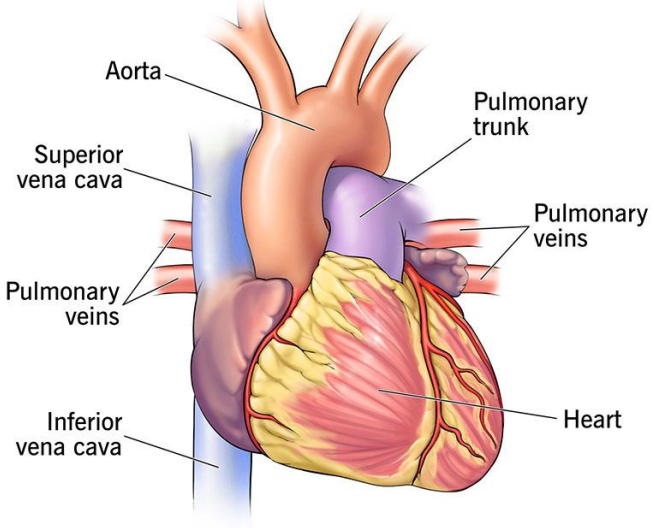
Cleveland Clinic ©2026

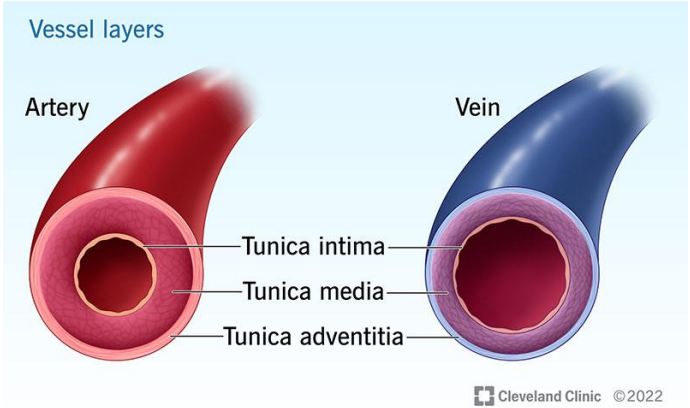
Heart Chambers

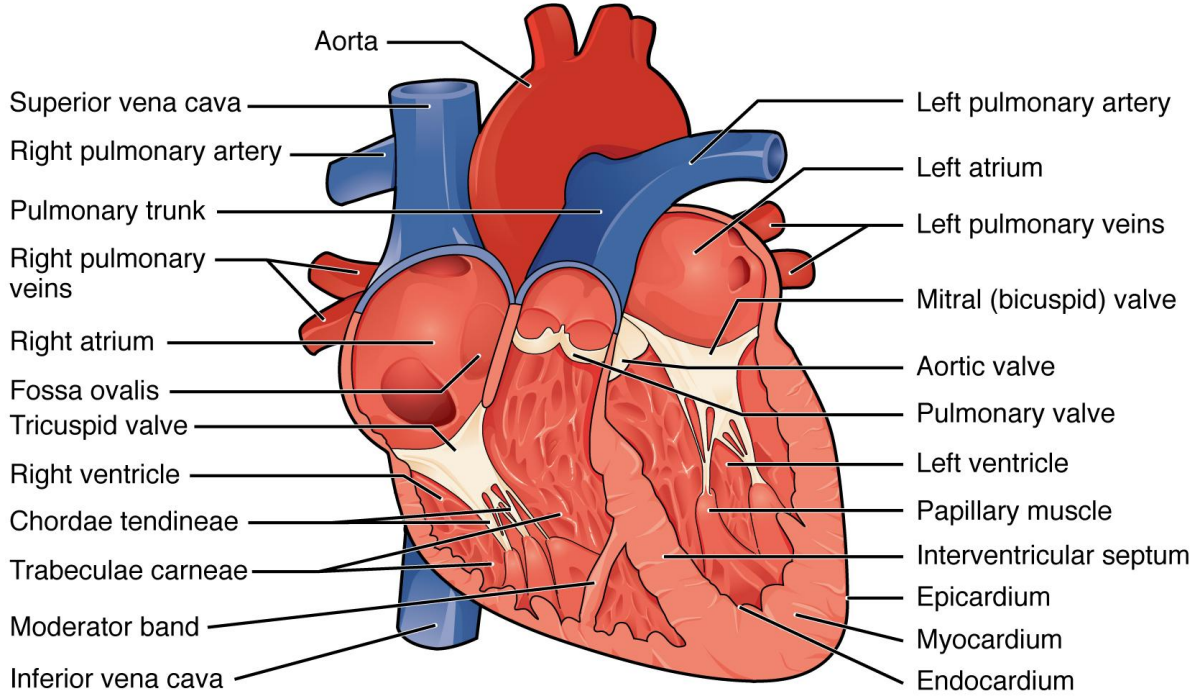


Cleveland Clinic ©2022

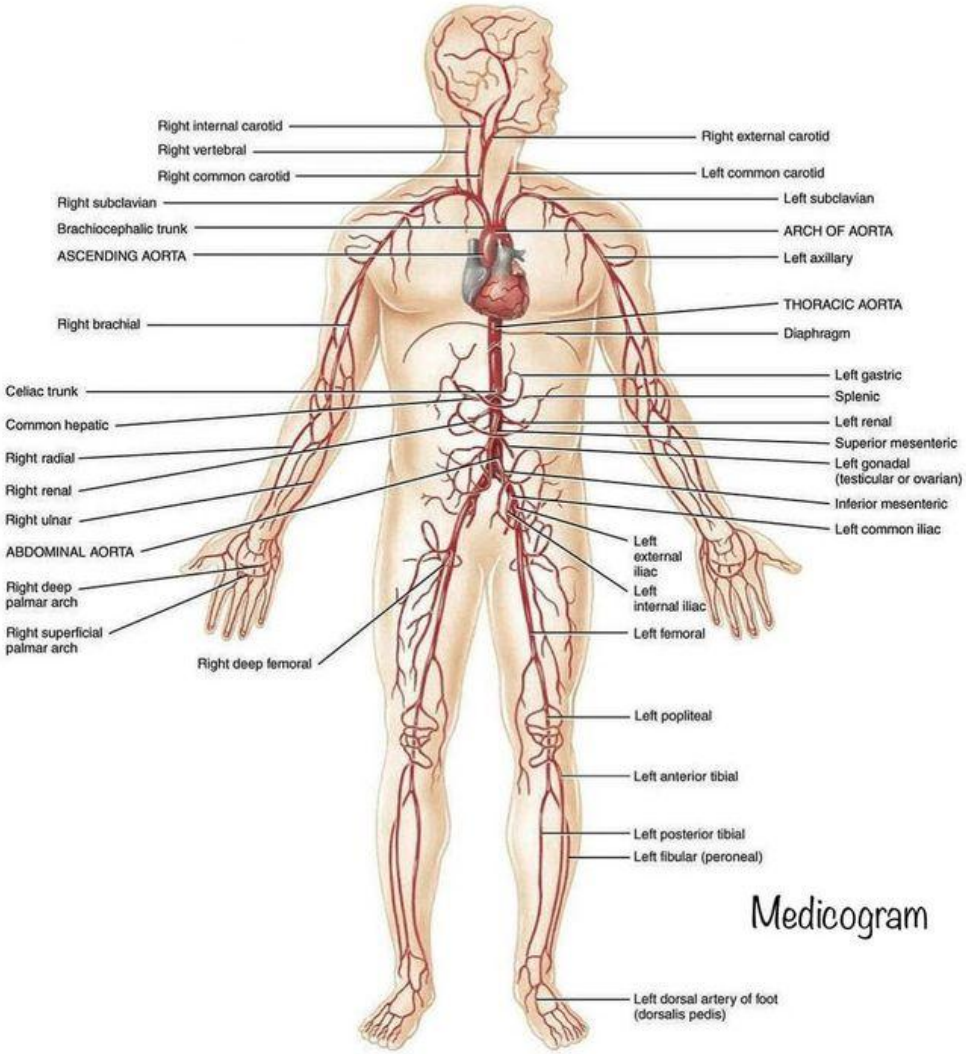
Great Vessels of the Heart

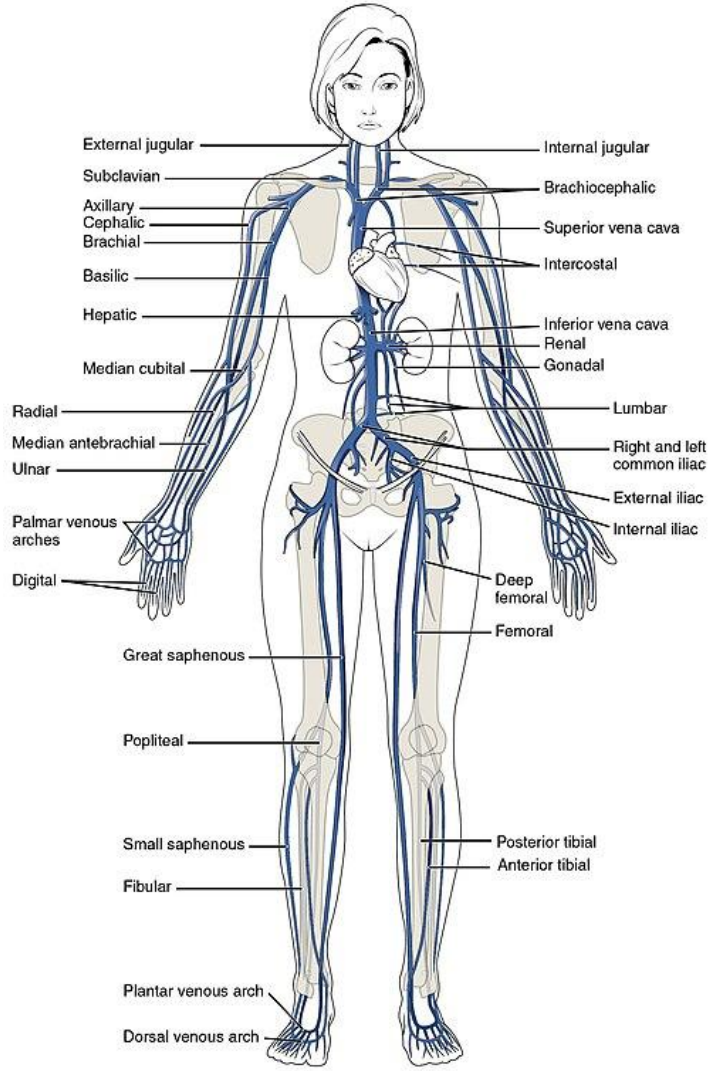




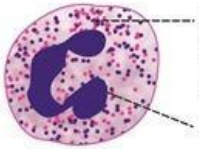


Anterior view


Right internal carotid
Right vertebral
Right common carotid
Right subclavian
Brachiocephalic trunk
ASCENDING AORTA
Right brachial
Celiac trunk
Common hepatic
Right radial
Right renal
Right ulnar
ABDOMINAL AORTA
Right deep palmar arch
Right superficial palmar arch
Right deep femoral
Right external carotid
Left common carotid
Left subclavian
ARCH OF AORTA
Left axillary
THORACIC AORTA
Diaphragm
Left gastric
Splenic
Left renal
Superior mesenteric
Left gonadal (testicular or ovarian)
Inferior mesenteric
Left common iliac
Left external iliac
Left internal iliac
Left femoral
Left popliteal
Left anterior tibial
Left posterior tibial
Left fibular (peroneal)
Left dorsal artery of foot (dorsalis pedis)
Medicogram


External jugular
Subclavian
Axillary
Cephalic
Brachial
Basilic
Hepatic
Median cubital
Radial
Median antebrachial
Ulnar
Palmar venous arches
Digital
Great saphenous
Popliteal
Small saphenous
Fibular
Plantar venous arch
Dorsal venous arch
Internal jugular
Brachiocephalic
Superior vena cava
Intercostal
Inferior vena cava
Renal
Gonadal
Lumbar
Right and left common iliac
External iliac
Internal iliac
Deep femoral
Femoral
Posterior tibial
Anterior tibial

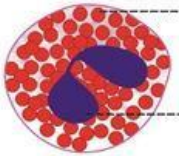
Neutrophil



Fine granules with eosin and methylene blue stain

Multilobed nucleus

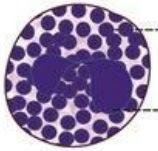
Eosinophil



Coarse granules with eosin stain

Bilobed nucleus

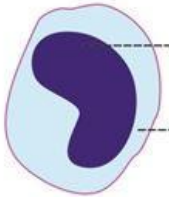
Basophil



Coarse granules with methylene blue stain

Bilobed nucleus

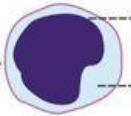
Monocyte



Nucleus pushed to one side

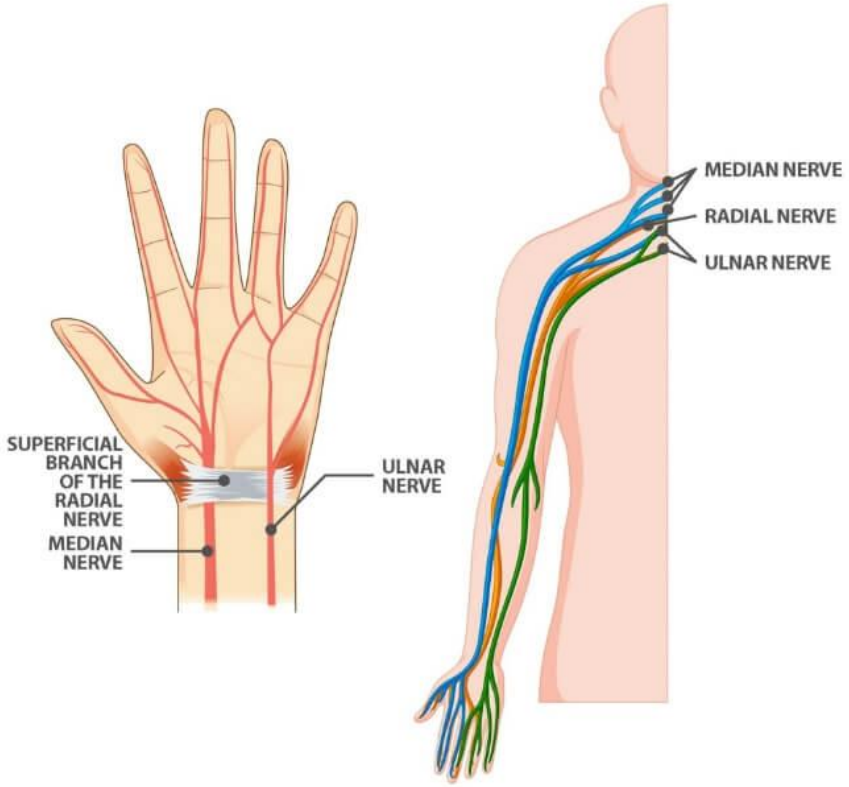
Clear cytoplasm

Lymphocyte

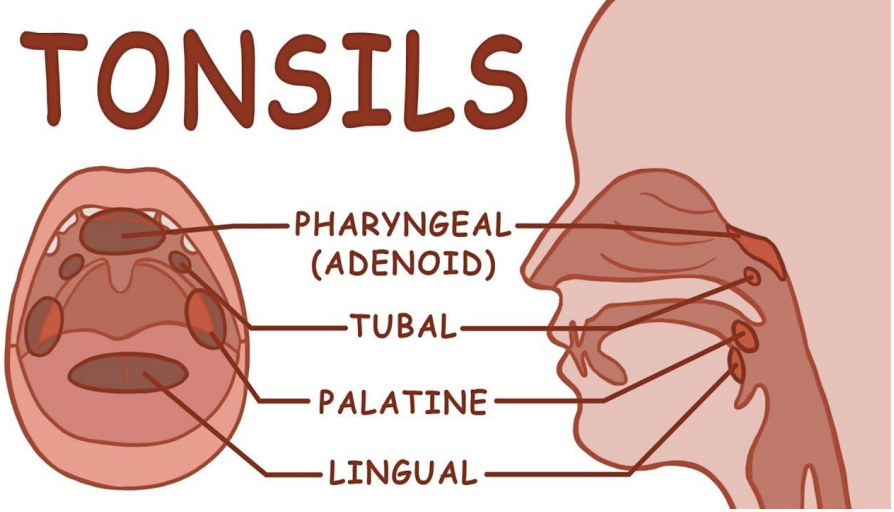


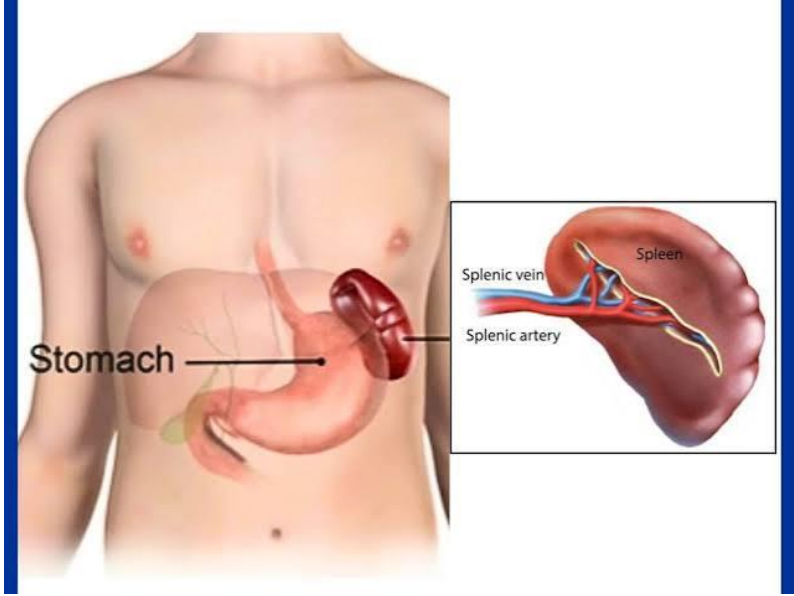
Clear cytoplasm

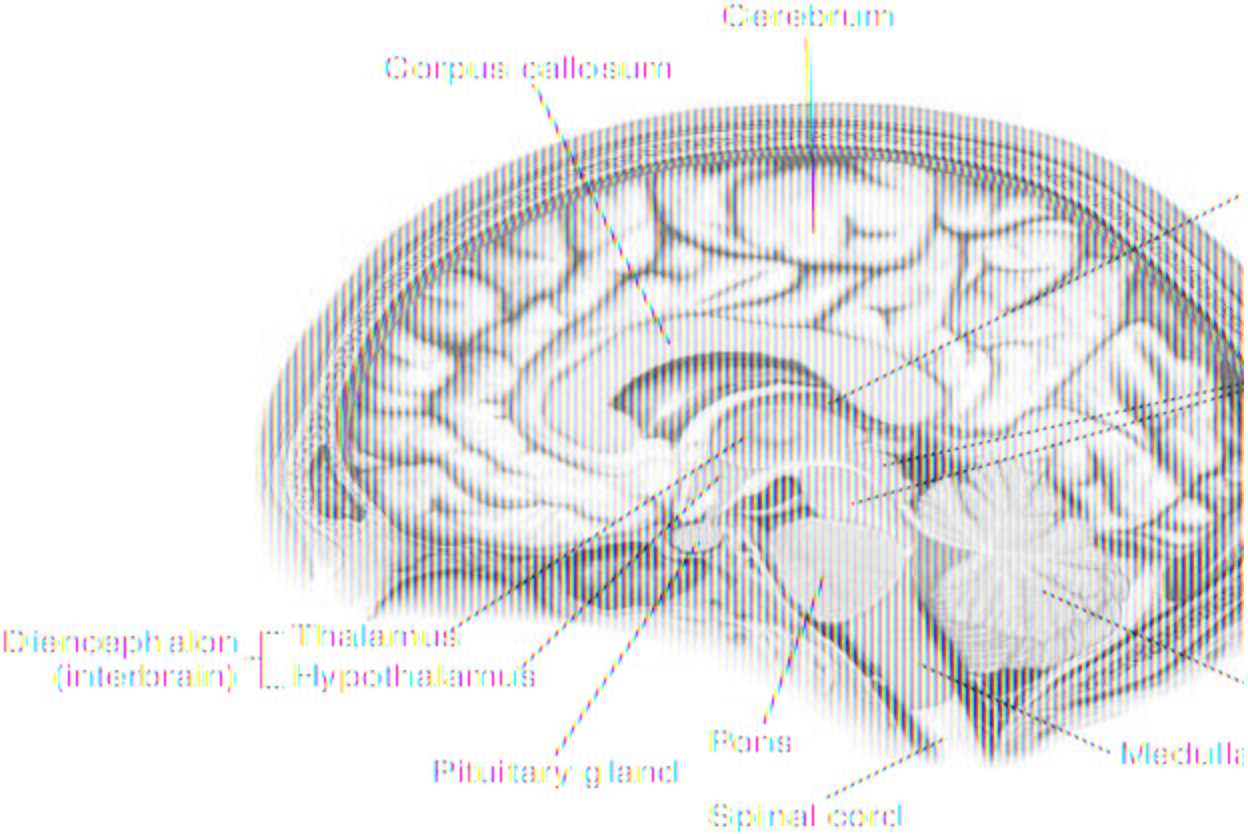
Nucleus occupying whole of cytoplasm

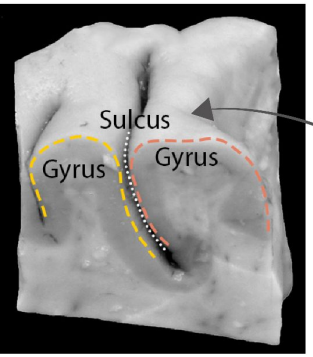


Anatomy of the Ulnar Neuritis

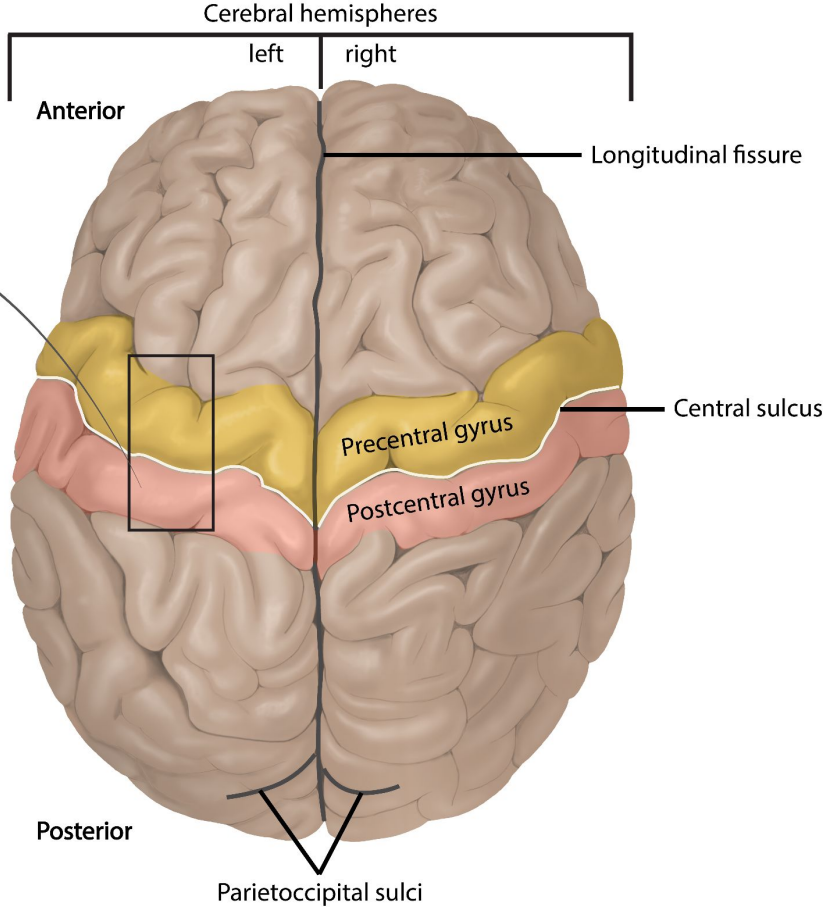

TONSILS
PHARYNGEAL
(ADENOID)
TUBAL
PALATINE
LINGUAL

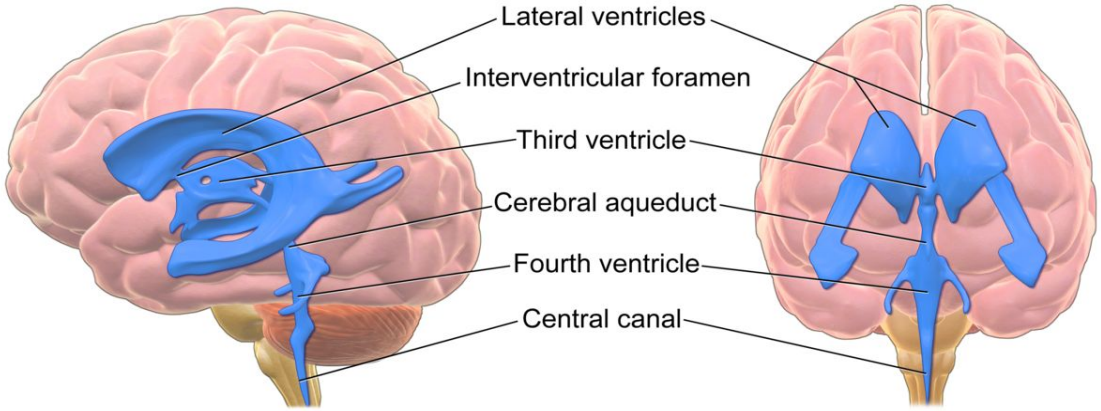

Stomach
Splenic vein
Spleen
Splenic artery


Cerebrum
Corpus callosum
Diencephalon
(interbrain)
Thalamus
Hypothalamus
Pituitary gland
Pons
Medulla
Spinal cord



Tissue block from a human brain





(lateral view)

(anterior view)

